# Radiografía cervical

Radiografía cervical ánteroposterior

Radiografía cervical lateral

[Radiografía cervical dinámica](#)



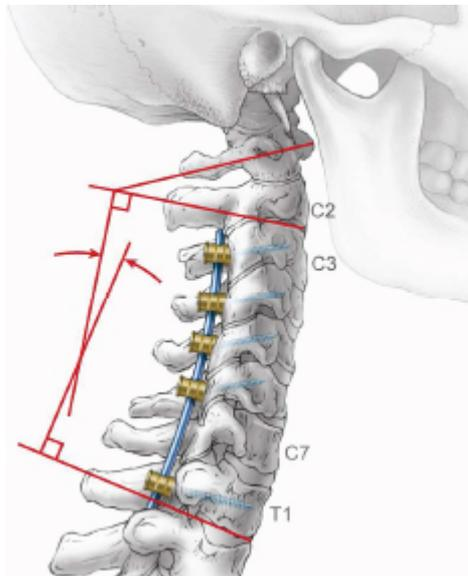

Medidas de interés de la alineación sagital

- (1) Lordosis C1-C2
- (2) Lordosis C2-C7 lordosis
- (3) Eje vertical sagital C2-C7
- (4) Centro de gravedad of head SVA (CGH-C7 SVA),
- (5) C1-C7 eje sagital vertical

<http://www.info-radiologie.ch/radiografia-cervical.php>



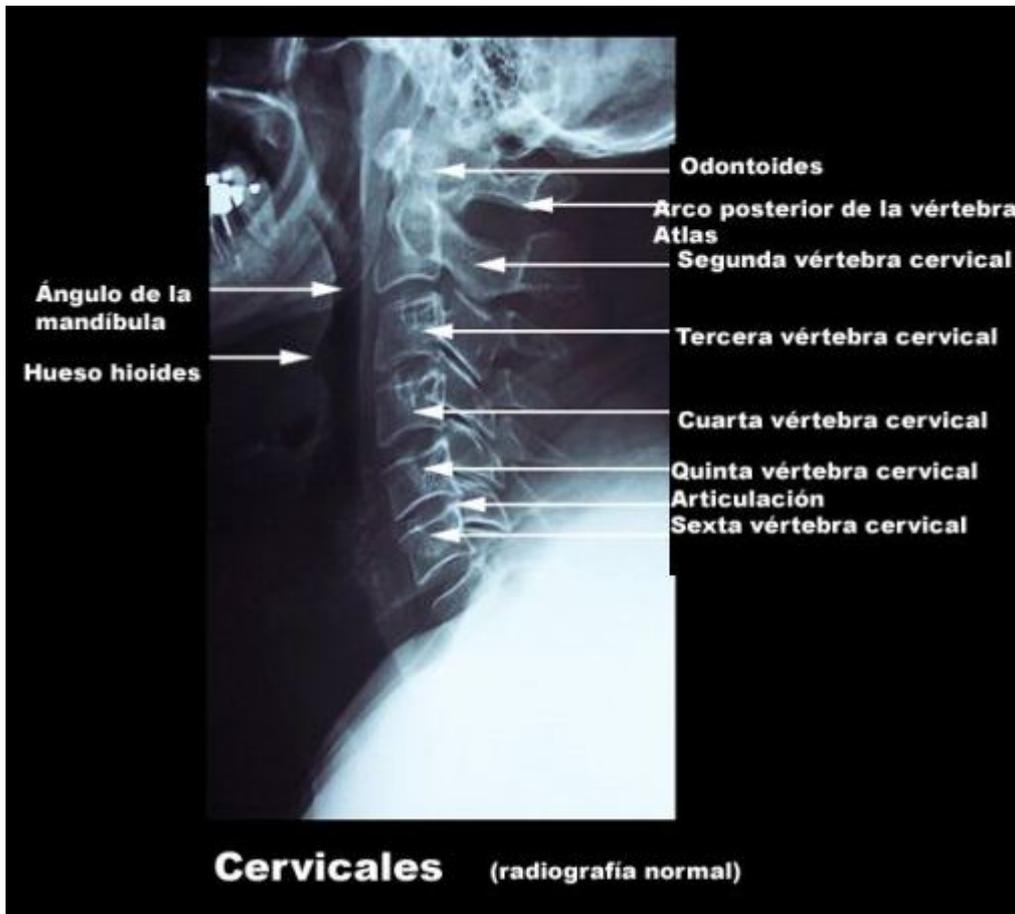

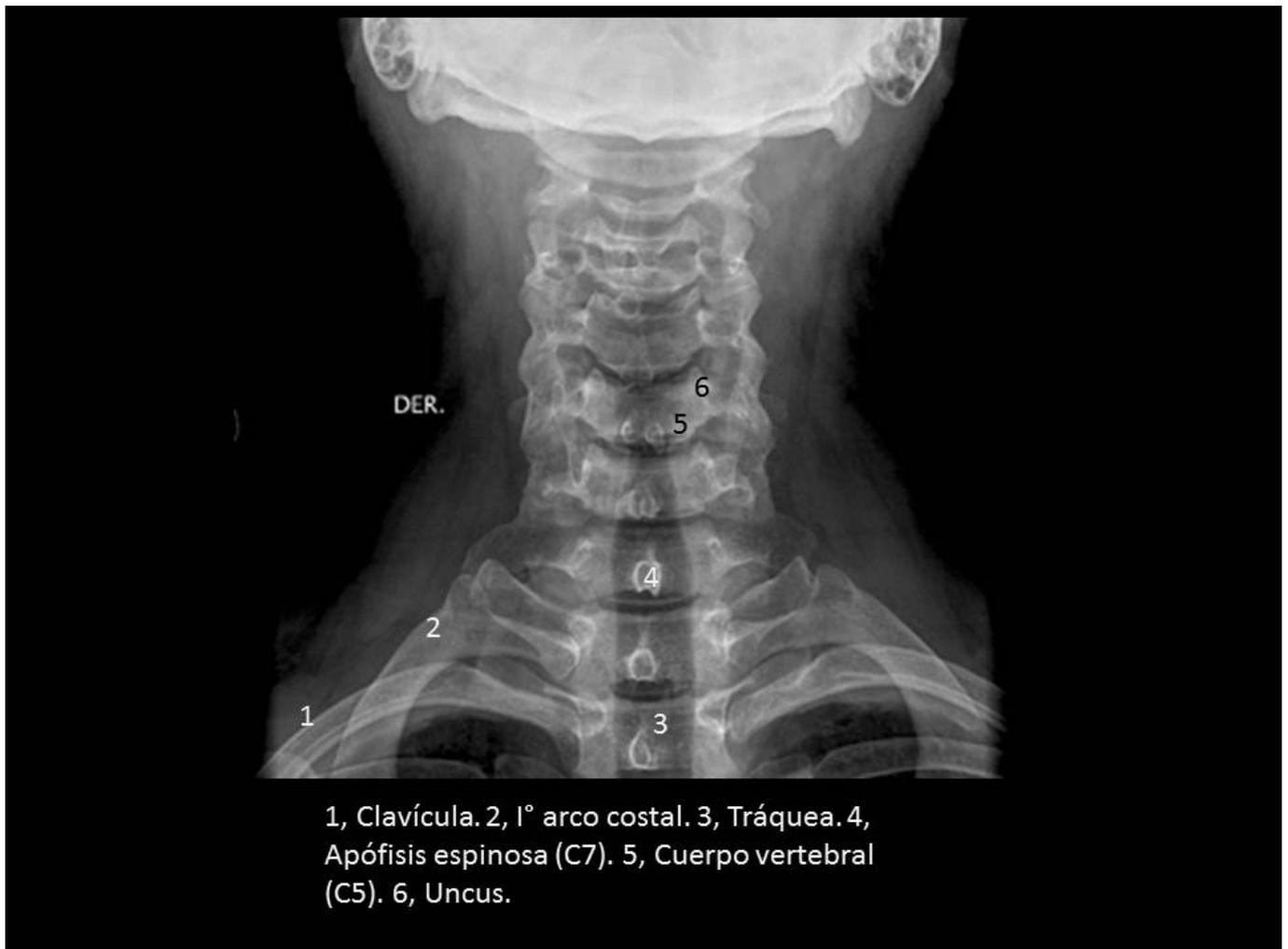

From:

<https://neurocirugiacontemporanea.es/wiki/> - **Neurocirugía Contemporánea ISSN 1988-2661**

Permanent link:

[https://neurocirugiacontemporanea.es/wiki/doku.php?id=radiografia\\_cervical](https://neurocirugiacontemporanea.es/wiki/doku.php?id=radiografia_cervical)

Last update: **2025/05/03 23:57**

