Punto medio en el borde posterior del foramen magnum.



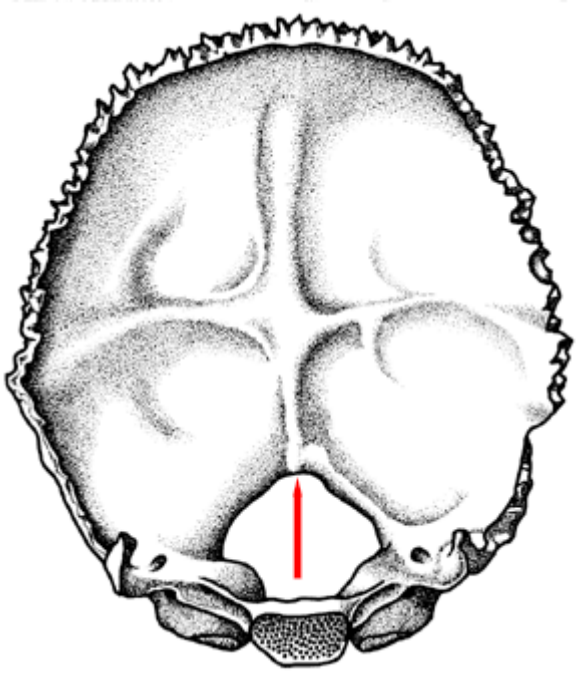

From:

<https://neurocirugiacontemporanea.es/wiki/> - **Neurocirugía Contemporánea**
ISSN 1988-2661

Permanent link:

<https://neurocirugiacontemporanea.es/wiki/doku.php?id=opistion>

Last update: **2025/05/04 00:03**

