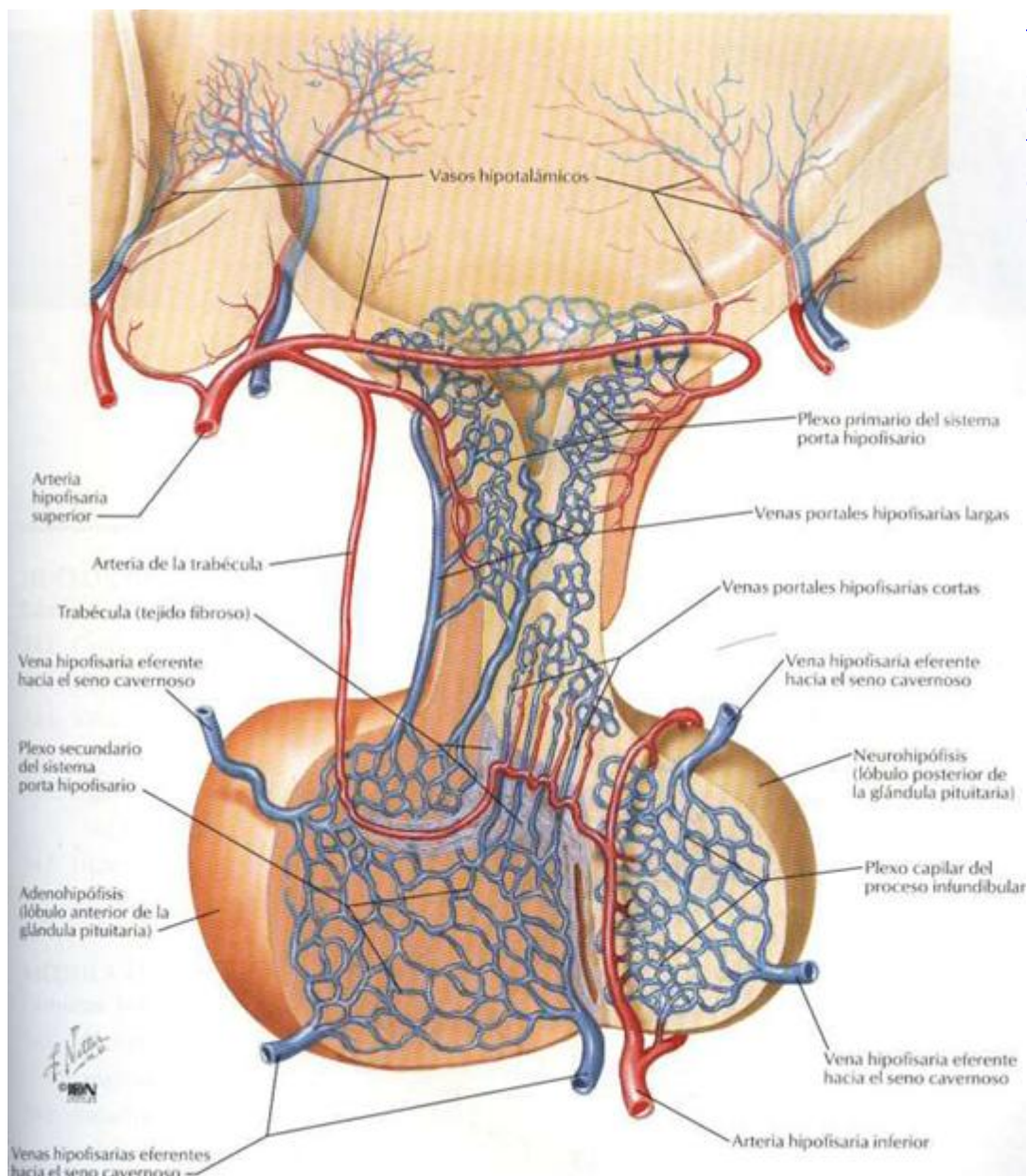




http://www.monografias.com/trabajos65/aparato-cardiovascular/aparato-cardiovascular_image043.jpg

La arteria hipofisaria inferior, nutre el lóbulo neural o posterior de la cápsula de la [glándula pituitaria](#).

Su alteración se asocia con lo que, se consideró [diabetes insípida](#) idiopática (Maghnie y col., 2004).

Bibliografía

Maghnie, Mohamad, Monica Altobelli, Natascia Di Iorgi, Eugenio Genovese, Giulia Meloni, Maria Luisa Manca-Bitti, Amnon Cohen, and Sergio Bernasconi. 2004. "Idiopathic Central Diabetes Insipidus Is Associated with Abnormal Blood Supply to the Posterior Pituitary Gland Caused by Vascular Impairment of the Inferior Hypophyseal Artery System." *The Journal of Clinical Endocrinology and Metabolism* 89 (4) (April): 1891-1896.

From:

<https://neurocirugiacontemporanea.es/wiki/> - **Neurocirugía Contemporánea** ISSN
1988-2661

Permanent link:

https://neurocirugiacontemporanea.es/wiki/doku.php?id=arteria_hipofisaria_inferior

Last update: **2025/05/04 00:01**

